



## FAST BASIC



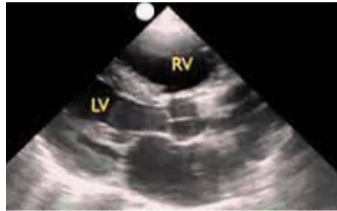

Parasternale asse lungo:  
-Spessore SIV



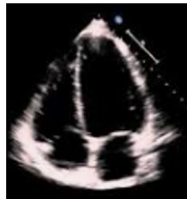

Apicale 4 camere:  
-Pattern transmitralico  
-Volume e cinetica Vsin



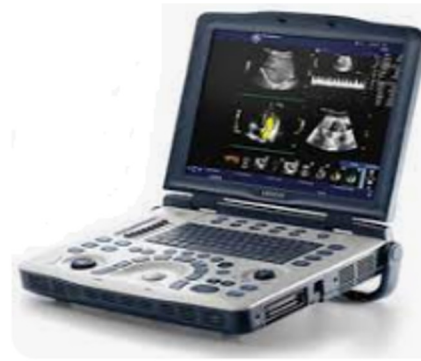

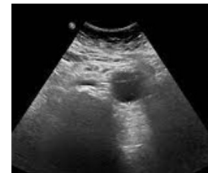

Aorta addominale:  
-Screening AAA



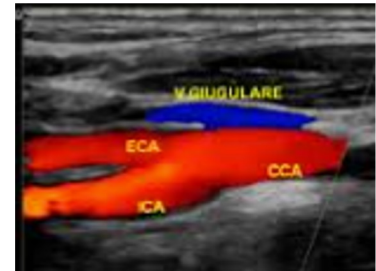

Biforcazione carotidea:  
-Stenosi >50%



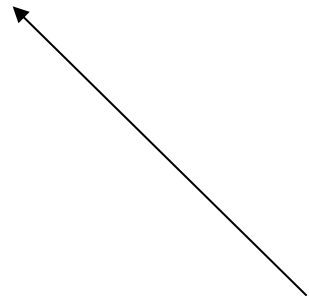

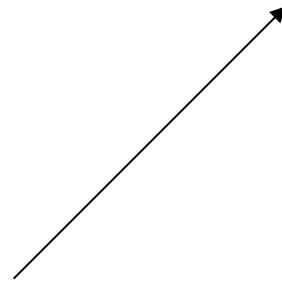

## FAST ADVANCED



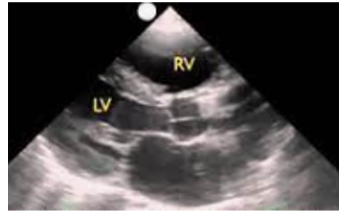

Parasternale asse lungo:

- Spessore SIV
- Calcificazioni aortiche



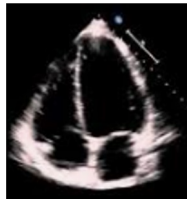

Apicale 4 camere:

- Pattern transmitralico
- Volume e cinetica Vsin
- Trombosi Vsin
- Dimensioni atrio sinistro
- Pressioni di riempimento
- PAPs

-Grasso epicardico



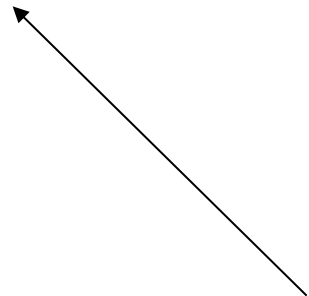

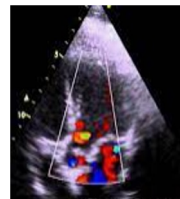

Apicale 5 camere:

- Stenosi aortica



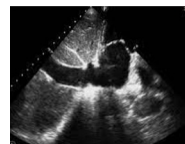

Sottocostale:

-VCI



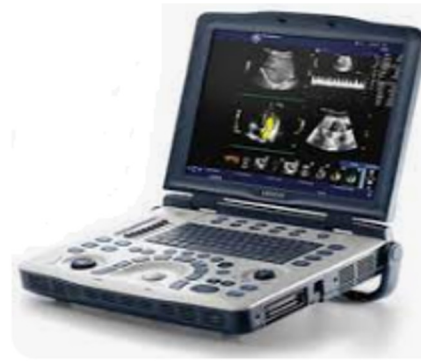

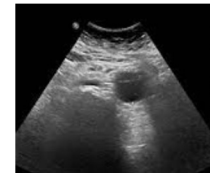

Aorta addominale:

- Screening AAA



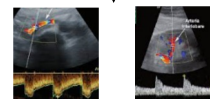

Ostio aa renali e corticale renale:

-INV



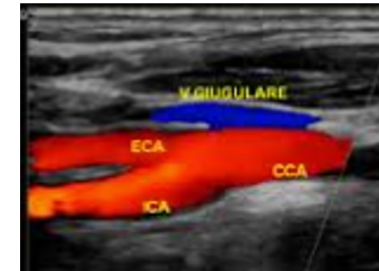

Biforcazione carotidea:

- Stenosi >50%
- Ricerca placche soft



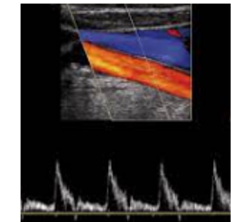

Arti inferiori:

- Stenosi >50%

-ABI

-TVP